VOL. XXI.—1906.

THE

JOURNAL OF LARYNGOLOGY

RHINOLOGY, AND OTOLOGY;

AN ANALYTICAL RECORD OF CURRENT LITERATURE

RELATING TO

THE THROAT, NOSE, AND EAR.

PUBLISHED MONTHLY.

Fondon:
ADLARD AND SON,
BARTHOLOMEW CLOSE.

BNTERED AT STATIONERS' HALL.

THE JOURNAL OF LARYNGOLOGY, RHINOLOGY, AND OTOLOGY.

Founded in 1887 by MORELL MACKENZIE and NORRIS WOLFENDEN.

EDITORS:

JOHN MACINTYRE, M.B., M.Ch., F.R.S.E.
DUNDAS GRANT, M.A., M.D., F.R.C.S.Eng.
ARTHUR SANDFORD, M.D., M.Ch.R.U.I.
W. MILLIGAN, M.D., M.Ch.

Managing Sub-Editor:

W. JOBSON HORNE, M.A., M.D., B.C.Cantab., M.R.C.P.Lond.

WITH THE CO-OPERATION OF

Drs. Price-Brown (Toronto), Cartaz (Paris), Bryson Delavan (New York),

Dodd (Chicago), Donelan (London), Clayton Fox (London),

Gray (Glasgow), Grazzi (Florence), Hicguet (Brussels),

Middlemass Hunt (Liverpool), Hutchison (Brighton), Joal (Paris), Kelly (Glasgow),

Lacoarret (Toulouse), Lichtwitz (Bordeaux), Lieven (Aix-la-Chapelle),

John N. Mackenzie (Baltimore), Prof. Massei (Naples), McCall (Bournemouth),

Meyjes (Amsterdam), Myles (New York), Holger Mygind (Copenhagen),

Chichele Nourse (London), Porter (St. Louis), Knowles Renshaw (Manchester),

Sachs (Hamburg), Sajous (Philadelphia), Sendziak (Warsaw), Sota (Seville),

StClair Thomson (London), Hunter Tod (London), Woods (Dublin),

Macleod Yearsley (London), and Ziem (Dantzic).

LIST OF PLATES.

PLATE. TO ILLUSTRATE MR. CUTHBERT MORTON'S PAPER ON SOME NEW INSTRUMENTS FOR REMOVING FOREIGN BODIES FROM THE BRONCHI BY DIRECT BRONCHOSCOPY 14 PLATE. TO ILLUSTRATE MR. HUGH E. JONES'S CASE OF ANGEIOMA OF THE AURICLE PORTRAIT OF THE LATE W. R. H. STEWART, F.R.C.S.ED. PLATE. TO ILLUSTRATE DR. PRICE-BROWN'S PAPER ON A NEW OPERATION FOR EXTREME CASES OF SEPTAL DEFLECTION, WITH PRESENTATION OF A SUCCESSFUL RESULT IN AN ADULT CASE PORTRAIT OF THE LATE W. SPENCER WATSON, M.B.LOND., F.R.C.S. ILLUSTRATIONS IN TEXT. AN ASSEPTIC SYRINGE TEMPERATURE CHART TO ILLUSTRATE DR. DUNDAS GRANT'S CASE OF JUGULAR BULB PYÆMIA AND CEREBELLAR ABSCESS CHART TO ILLUSTRATE SIR A. E. WRIGHT'S REMARKS EXPLANATORY OF THE TREATMENT OF DR. SCANES SPICER'S CASE OF INOPERABLE CANCER OF THE FAUCES FIGS. 1—9.—TO ILLUSTRATE DR. DUNDAS GRANT'S ADDRESS ON SOME PRACTICAL PROBLEMS IN OTOLOGY AND RHINOLOGY FIGS. 1—6.—DURATION CHARTS . 408—412 FIG. 7.—THE INSPIRATORY NASAL DOUCHE . 418	LIBI UF FLAIES.
PLATE. TO ILLUSTRATE MR. CUTHBERT MORTON'S PAPER ON SOME NEW INSTRUMENTS FOR REMOVING FOREIGN BODIES FROM THE BRONCHI BY DIRECT BRONCHOSCOPY PLATE. TO ILLUSTRATE MR. HUGH E. JONES'S CASE OF ANGEIOMA OF THE AURICLE PORTRAIT OF THE LATE W. R. H. STEWART, F.R.C.S.ED. PLATE. TO ILLUSTRATE DR. PRICE-BROWN'S PAPER ON A NEW OPERATION FOR EXTREME CASES OF SEPTAL DEFLECTION, WITH PRESENTATION OF A SUCCESSFUL RESULT IN AN ADULT CASE PORTRAIT OF THE LATE W. SPENCER WATSON, M.B.LOND., F.R.C.S. ILLUSTRATIONS IN TEXT. AN ASEPTIC SYRINGE TEMPERATURE CHART TO ILLUSTRATE DR. DUNDAS GRANT'S CASE OF JUGULAR BULB PYÆMIA AND CEREBELLAR ABSCESS ILS CHART TO ILLUSTRATE SIR A. E. WRIGHT'S REMARKS EXPLANATORY OF THE TREATMENT OF DR. SCANES SPICER'S CASE OF INOPERABLE CANCER OF THE FAUCES FIGS. 1—9.—TO ILLUSTRATE DR. DUNDAS GRANT'S ADDRESS ON SOME PRACTICAL PROBLEMS IN OTOLOGY AND RHINOLOGY FIGS. 1—6.—DURATION CHARTS 408—412 FIG. 7.—THE INSPIRATORY NASAL DOUCHE 418	
FROM THE BRONCHI BY DIRECT BRONCHOSCOPY PLATE. TO ILLUSTRATE MR. HUGH E. JONES'S CASE OF ANGEIOMA OF THE AURICLE PORTRAIT OF THE LATE W. R. H. STEWART, F.R.C.S.ED. PLATE. TO ILLUSTRATE DR. PRICE-BROWN'S PAPER ON A NEW OPERATION FOR EXTREME CASES OF SEPTAL DEFLECTION, WITH PRESENTATION OF A SUCCESSFUL RESULT IN AN ADULT CASE PORTRAIT OF THE LATE W. SPENCER WATSON, M.B.LOND., F.R.C.S. ILLUSTRATIONS IN TEXT. AN ASEPTIC SYRINGE TEMPERATURE CHART TO ILLUSTRATE DR. DUNDAS GRANT'S CASE OF JUGULAR BULB PYÆMIA AND CEREBELLAR ABSCESS 115 CHART TO ILLUSTRATE SIR A. E. WRIGHT'S REMARKS EXPLANATORY OF THE TREATMENT OF DR. SCANES SPICER'S CASE OF INOPERABLE CANCER OF THE FAUCES FIGS. 1—9.—TO ILLUSTRATE DR. DUNDAS GRANT'S ADDRESS ON SOME PRACTICAL PROBLEMS IN OTOLOGY AND RHINOLOGY FIGS. 1—6.—DURATION CHARTS 408—412 FIG. 7.—THE INSPIRATORY NASAL DOUCHE 418	
FROM THE BRONCHI BY DIRECT BRONCHOSCOPY PLATE. TO ILLUSTRATE MR. HUGH E. JONES'S CASE OF ANGEIOMA OF THE AURICLE PORTRAIT OF THE LATE W. R. H. STEWART, F.R.C.S.ED. PLATE. TO ILLUSTRATE DR. PRICE-BROWN'S PAPER ON A NEW OPERATION FOR EXTREME CASES OF SEPTAL DEFLECTION, WITH PRESENTATION OF A SUCCESSFUL RESULT IN AN ADULT CASE PORTRAIT OF THE LATE W. SPENCER WATSON, M.B.LOND., F.R.C.S. ILLUSTRATIONS IN TEXT. AN ASEPTIC SYRINGE TEMPERATURE CHART TO ILLUSTRATE DR. DUNDAS GRANT'S CASE OF JUGULAR BULB PYÆMIA AND CEREBELLAR ABSCESS 115 CHART TO ILLUSTRATE SIR A. E. WRIGHT'S REMARKS EXPLANATORY OF THE TREATMENT OF DR. SCANES SPICER'S CASE OF INOPERABLE CANCER OF THE FAUCES FIGS. 1—9.—TO ILLUSTRATE DR. DUNDAS GRANT'S ADDRESS ON SOME PRACTICAL PROBLEMS IN OTOLOGY AND RHINOLOGY FIGS. 1—6.—DURATION CHARTS 408—412 FIG. 7.—THE INSPIRATORY NASAL DOUCHE 418	
PLATE. TO ILLUSTRATE MR. HUGH E. JONES'S CASE OF ANGEIOMA OF THE AURICLE PORTRAIT OF THE LATE W. R. H. STEWART, F.R.C.S.ED. PLATE. TO ILLUSTRATE DR. PRICE-BROWN'S PAPER ON A NEW OPERATION FOR EXTREME CASES OF SEPTAL DEFLECTION, WITH PRESENTATION OF A SUCCESSFUL RESULT IN AN ADULT CASE PORTRAIT OF THE LATE W. SPENCER WATSON, M.B.LOND., F.R.C.S. ILLUSTRATIONS IN TEXT. AN ASEPTIC SYRINGE TEMPERATURE CHART TO ILLUSTRATE DR. DUNDAS GRANT'S CASE OF JUGULAR BULB PYÆMIA AND CEREBELLAR ABSCESS 115 CHART TO ILLUSTRATE SIR A. E. WRIGHT'S REMARKS EXPLANATORY OF THE TREATMENT OF DR. SCANES SPICER'S CASE OF INOPERABLE CANCER OF THE FAUCES FIGS. 1—9.—TO ILLUSTRATE DR. DUNDAS GRANT'S ADDRESS ON SOME PRACTICAL PROBLEMS IN OTOLOGY AND RHINOLOGY FIGS. 1—6.—DURATION CHARTS 408—412 FIG. 7.—THE INSPIRATORY NASAL DOUCHE 418	
THE AURICLE PORTRAIT OF THE LATE W. R. H. STEWART, F.R.C.S.ED. PLATE. TO ILLUSTRATE DR. PRICE-BROWN'S PAPER ON A NEW OPERATION FOR EXTREME CASES OF SEPTAL DEFLECTION, WITH PRESENTATION OF A SUCCESSFUL RESULT IN AN ADULT CASE OPERATION OF THE LATE W. SPENCER WATSON, M.B.LOND., F.R.C.S. ILLUSTRATIONS IN TEXT. AN ASEPTIC SYRINGE TEMPERATURE CHART TO ILLUSTRATE DR. DUNDAS GRANT'S CASE OF JUGULAR BULB PYÆMIA AND CEREBELLAR ABSCESS INTERPRETATIONS OF THE TREATMENT OF DR. SCANES SPICER'S CASE OF INOPERABLE CANCER OF THE FAUCES FIGS. 1—9.—TO ILLUSTRATE DR. DUNDAS GRANT'S ADDRESS ON SOME PRACTICAL PROBLEMS IN OTOLOGY AND RHINOLOGY FIGS. 1—6.—DURATION CHARTS FIG. 7.—THE INSPIRATORY NASAL DOUCHE 418	
PLATE. TO ILLUSTRATE DR. PRICE-BROWN'S PAPER ON A NEW OPERATION FOR EXTREME CASES OF SEPTAL DEFLECTION, WITH PRESENTATION OF A SUCCESSFUL RESULT IN AN ADULT CASE 313 PORTRAIT OF THE LATE W. SPENCER WATSON, M.B.LOND., F.R.C.S. 585 ILLUSTRATIONS IN TEXT. AN ASEPTIC SYRINGE TEMPERATURE CHART TO ILLUSTRATE DR. DUNDAS GRANT'S CASE OF JUGULAR BULB PYÆMIA AND CEREBELLAR ABSCESS 115 CHART TO ILLUSTRATE SIR A. E. WRIGHT'S REMARKS EXPLANATORY OF THE TREATMENT OF DR. SCANES SPICER'S CASE OF INOPERABLE CANCER OF THE FAUCES FIGS. 1—9.—TO ILLUSTRATE DR. DUNDAS GRANT'S ADDRESS ON SOME PRACTICAL PROBLEMS IN OTOLOGY AND RHINOLOGY FIGS. 1—6.—DURATION CHARTS 408—412 FIG. 7.—THE INSPIRATORY NASAL DOUCHE 418	
PLATE. TO ILLUSTRATE DR. PRICE-BROWN'S PAPER ON A NEW OPERATION FOR EXTREME CASES OF SEPTAL DEFLECTION, WITH PRESENTATION OF A SUCCESSFUL RESULT IN AN ADULT CASE 313 PORTRAIT OF THE LATE W. SPENCER WATSON, M.B.LOND., F.R.C.S. 585 ILLUSTRATIONS IN TEXT. AN ASEPTIC SYRINGE TEMPERATURE CHART TO ILLUSTRATE DR. DUNDAS GRANT'S CASE OF JUGULAR BULB PYÆMIA AND CEREBELLAR ABSCESS 115 CHART TO ILLUSTRATE SIR A. E. WRIGHT'S REMARKS EXPLANATORY OF THE TREATMENT OF DR. SCANES SPICER'S CASE OF INOPERABLE CANCER OF THE FAUCES FIGS. 1—9.—TO ILLUSTRATE DR. DUNDAS GRANT'S ADDRESS ON SOME PRACTICAL PROBLEMS IN OTOLOGY AND RHINOLOGY FIGS. 1—6.—DURATION CHARTS 408—412 FIG. 7.—THE INSPIRATORY NASAL DOUCHE 418	PORTRAIT OF THE LATE W. R. H. STEWART, F.R.C.S.ED. 21
OPERATION FOR EXTREME CASES OF SEPTAL DEFLECTION, WITH PRESENTATION OF A SUCCESSFUL RESULT IN AN ADULT CASE PORTRAIT OF THE LATE W. SPENCER WATSON, M.B.LOND., F.R.C.S. ILLUSTRATIONS IN TEXT. AN ASEPTIC SYRINGE TEMPERATURE CHART TO ILLUSTRATE DR. DUNDAS GRANT'S CASE OF JUGULAR BULB PYÆMIA AND CEREBELLAR ABSCESS INTERMINATIONS IN TEXT. CHART TO ILLUSTRATE SIR A. E. WRIGHT'S REMARKS EXPLANATORY OF THE TREATMENT OF DR. SCANES SPICER'S CASE OF INOPERABLE CANCER OF THE FAUCES FIGS. 1—9.—TO ILLUSTRATE DR. DUNDAS GRANT'S ADDRESS ON SOME PRACTICAL PROBLEMS IN OTOLOGY AND RHINOLOGY FIGS. 1—6.—DURATION CHARTS FIG. 7.—THE INSPIRATORY NASAL DOUCHE 418	•
WITH PRESENTATION OF A SUCCESSFUL RESULT IN AN ADULT CASE PORTRAIT OF THE LATE W. SPENCER WATSON, M.B.LOND., F.R.C.S. ILLUSTRATIONS IN TEXT. AN ASEPTIC SYRINGE TEMPERATURE CHART TO ILLUSTRATE DR. DUNDAS GRANT'S CASE OF JUGULAR BULB PYÆMIA AND CEREBELLAR ABSCESS	
ADULT CASE PORTRAIT OF THE LATE W. SPENCER WATSON, M.B.LOND., F.R.C.S. ILLUSTRATIONS IN TEXT. AN ASEPTIC SYRINGE TEMPERATURE CHART TO ILLUSTRATE DR. DUNDAS GRANT'S CASE OF JUGULAR BULB PYÆMIA AND CEREBELLAR ABSCESS	*
PORTRAIT OF THE LATE W. SPENCER WATSON, M.B.LOND., F.R.C.S. 585 ILLUSTRATIONS IN TEXT. An Aseptic Syringe 108 Temperature Chart to Illustrate Dr. Dundas Grant's Case of Jugular Bulb Pyæmia and Cerebellar Abscess . 115 Chart to Illustrate Sir A. E. Wright's Remarks explanatory of the Treatment of Dr. Scanes Spicer's Case of Inoperable Cancer of the Fauces 268 Figs. 1—9.—To Illustrate Dr. Dundas Grant's Address on Some Practical Problems in Otology and Rhinology Figs. 1—6.—Duration Charts . 408—412 Fig. 7.—The Inspiratory Nasal Douche . 418	
ILLUSTRATIONS IN TEXT. AN ASEPTIC SYRINGE TEMPERATURE CHART TO ILLUSTRATE DR. DUNDAS GRANT'S CASE OF JUGULAR BULB PYÆMIA AND CEREBELLAR ABSCESS	
ILLUSTRATIONS IN TEXT. An Aseptic Syringe 108 Temperature Chart to Illustrate Dr. Dundas Grant's Case of Jugular Bulb Pyæmia and Cerebellar Abscess . 115 Chart to Illustrate Sir A. E. Wright's Remarks explanatory of the Treatment of Dr. Scanes Spicer's Case of Inoperable Cancer of the Fauces 268 Figs. 1—9.—To Illustrate Dr. Dundas Grant's Address on Some Practical Problems in Otology and Rhinology Figs. 1—6.—Duration Charts	·
AN ASEPTIC SYRINGE 108 TEMPERATURE CHART TO ILLUSTRATE DR. DUNDAS GRANT'S CASE OF JUGULAR BULB PYÆMIA AND CEREBELLAR ABSCESS . 115 CHART TO ILLUSTRATE SIR A. E. WRIGHT'S REMARKS EXPLANATORY OF THE TREATMENT OF DR. SCANES SPICER'S CASE OF INOPERABLE CANCER OF THE FAUCES 268 FIGS. 1—9.—TO ILLUSTRATE DR. DUNDAS GRANT'S ADDRESS ON SOME PRACTICAL PROBLEMS IN OTOLOGY AND RHINOLOGY FIGS. 1—6.—DURATION CHARTS . 408—412 FIG. 7.—THE INSPIRATORY NASAL DOUCHE . 418	F.10.0.p.
AN ASEPTIC SYRINGE 108 TEMPERATURE CHART TO ILLUSTRATE DR. DUNDAS GRANT'S CASE OF JUGULAR BULB PYÆMIA AND CEREBELLAR ABSCESS . 115 CHART TO ILLUSTRATE SIR A. E. WRIGHT'S REMARKS EXPLANATORY OF THE TREATMENT OF DR. SCANES SPICER'S CASE OF INOPERABLE CANCER OF THE FAUCES 268 FIGS. 1—9.—TO ILLUSTRATE DR. DUNDAS GRANT'S ADDRESS ON SOME PRACTICAL PROBLEMS IN OTOLOGY AND RHINOLOGY FIGS. 1—6.—DURATION CHARTS . 408—412 FIG. 7.—THE INSPIRATORY NASAL DOUCHE . 418	
AN ASEPTIC SYRINGE 108 TEMPERATURE CHART TO ILLUSTRATE DR. DUNDAS GRANT'S CASE OF JUGULAR BULB PYÆMIA AND CEREBELLAR ABSCESS . 115 CHART TO ILLUSTRATE SIR A. E. WRIGHT'S REMARKS EXPLANATORY OF THE TREATMENT OF DR. SCANES SPICER'S CASE OF INOPERABLE CANCER OF THE FAUCES 268 FIGS. 1—9.—TO ILLUSTRATE DR. DUNDAS GRANT'S ADDRESS ON SOME PRACTICAL PROBLEMS IN OTOLOGY AND RHINOLOGY FIGS. 1—6.—DURATION CHARTS . 408—412 FIG. 7.—THE INSPIRATORY NASAL DOUCHE . 418	
AN ASEPTIC SYRINGE 108 TEMPERATURE CHART TO ILLUSTRATE DR. DUNDAS GRANT'S CASE OF JUGULAR BULB PYÆMIA AND CEREBELLAR ABSCESS . 115 CHART TO ILLUSTRATE SIR A. E. WRIGHT'S REMARKS EXPLANATORY OF THE TREATMENT OF DR. SCANES SPICER'S CASE OF INOPERABLE CANCER OF THE FAUCES 268 FIGS. 1—9.—TO ILLUSTRATE DR. DUNDAS GRANT'S ADDRESS ON SOME PRACTICAL PROBLEMS IN OTOLOGY AND RHINOLOGY FIGS. 1—6.—DURATION CHARTS . 408—412 FIG. 7.—THE INSPIRATORY NASAL DOUCHE . 418	IT I HOWD APPLOATO IN MUNUM
An Aseptic Syringe Temperature Chart to Illustrate Dr. Dundas Grant's Case of Jugular Bulb Pyæmia and Cerebellar Abscess	ILLUSTRATIONS IN TEXT.
TEMPERATURE CHART TO ILLUSTRATE DR. DUNDAS GRANT'S CASE OF JUGULAR BULB PYÆMIA AND CEREBELLAR ABSCESS	PAG
JUGULAR BULB PYÆMIA AND CEREBELLAR ABSCESS	An Aseptic Syringe 10
CHART TO ILLUSTRATE SIR A. E. WRIGHT'S REMARKS EXPLANATORY OF THE TREATMENT OF DR. SCANES SPICER'S CASE OF INOPERABLE CANCER OF THE FAUCES FIGS. 1—9.—To ILLUSTRATE DR. DUNDAS GRANT'S ADDRESS ON SOME PRACTICAL PROBLEMS IN OTOLOGY AND RHINOLOGY FIGS. 1—6.—DURATION CHARTS FIG. 7.—THE INSPIRATORY NASAL DOUCHE 418	TEMPERATURE CHART TO ILLUSTRATE DR. DUNDAS GRANT'S CASE OF
of the Treatment of Dr. Scanes Spicer's Case of Inoperable Cancer of the Fauces 268 Figs. 1—9.—To Illustrate Dr. Dundas Grant's Address on Some Practical Problems in Otology and Rhinology Figs. 1—6.—Duration Charts 408—412 Fig. 7.—The Inspiratory Nasal Douche 418	Jugular Bulb Pyæmia and Cerebellar Abscess 11
CANCER OF THE FAUCES 268 FIGS. 1—9.—TO ILLUSTRATE DR. DUNDAS GRANT'S ADDRESS ON SOME PRACTICAL PROBLEMS IN OTOLOGY AND RHINOLOGY FIGS. 1—6.—DURATION CHARTS 408—412 FIG. 7.—THE INSPIRATORY NASAL DOUCHE 418	CHART TO ILLUSTRATE SIR A. E. WRIGHT'S REMARKS EXPLANATORY
Figs. 1—9.—To Illustrate Dr. Dundas Grant's Address on Some Practical Problems in Otology and Rhinology Figs. 1—6.—Duration Charts	OF THE TREATMENT OF DR. SCANES SPICER'S CASE OF INOPERABLE
Practical Problems in Otology and Rhinology Figs. 1—6.—Duration Charts 408—412 Fig. 7.—The Inspiratory Nasal Douche 418	CANCER OF THE FAUCES 26
Figs. 1—6.—Duration Charts	Figs. 1—9.—To Illustrate Dr. Dundas Grant's Address on Some
Fig. 7.—The Inspiratory Nasal Douche 418	PRACTICAL PROBLEMS IN OTOLOGY AND RHINOLOGY
	Figs. 1—6.—Duration Charts
	Fig. 7.—The Inspiratory Nasal Douche 41
FIG. 8.—SONDERMANN'S NASAL SUCTION APPARATUS 419	Fig. 8.—Sondermann's Nasal Suction Apparatus 41
Fig. 9.—Leduc's Laryngeal Powder Inhaler . 420	

The Index (pp. i—liii) to Volume XX is now ready, and copies have been forwarded to Subscribers. The price to non-subscribers is 2/-.

CO	N	T	F	M	T	C
\mathbf{c}	TA		Ľ	ΤA		v.

Special Articles—	PAGE
A Case of Inoperable Cancer of the Fauces, the Pharynx, the Tongue, and the Cervical Glands that has shown Marked Amelioration after Treat- ment for Ten Weeks with a Bacterial Vaccine of Micrococcus Neo-	
formans.—Scanes Spicer. Remarks Explanatory of the Treatment by Professor A. E. Wright, F.R.S. (with Chart)	265
Some Points in the Diagnosis of the Complications of Temporal Bone Disease based upon a Study of 135 Fatal Cases.—A. L. Whitehead	269
Some Further Experiences of the Operative Treatment of Scarlatinal Otitis.—A. Knyvett Gordon	275
The Mode of Continuity of the Fibres of the Auditory Nerve with the Auditory Sense Epithelium and with the Nuclei in the Hind Brain. —John Cameron and W. Milligan	278
The Influence of Pregnancy and Parturition upon Certain Forms of Progressive Deafness.—W. MILLIGAN	280
Notes—	
The Tenth Congress of the Italian Laryngological, Otological, and	
	283
Laryngological Society of London	283
American Laryngological, Rhinological, and Otological Society	284
Societies' Proceedings—	
Parisian Society of Laryngology, Otology, and Rhinology.—Communications by Dr. Bosviel, Dr. Bellin, Dr. Fiocre, Dr. Koenig, Dr. Paul Laurens, Dr. Heckel, Dr. Boulay, Dr. Lubet-Barbon,	
Dr. Furet, Dr. Luc	284
Austrian Otological Society. Communications by F. Alt, Otto Grosser, H. Neumann, Ernest Urbantschitsch, Hugo Frey	289
LARYNGOLOGICAL SOCIETY OF LONDON. Communications by Scanes Spicer, Professor A. E. Wright, H. Barwell, J. W. Bond, E. A.	
Peters, Stuart Low	292
British Laryngological, Rhinological, and Otological Association. Communications by Stuart Low, Andrew Wylie, Mayo Collier, W. H. Kelson, Dan McKenzie, R. H. Woods	
Abstracts—	
PHARYNX AND NASO-PHARYNX.—The Pharyngeal Reflex.—Tumour of the Left Half of the Face originating in the Roof of the Pharynx Nose.—A Case of Congenital Complete Osseous Atresia of the Right Nasal Fossa.—A New Mode of Access in the Operation for Malignant	301
Nasal Tumours	302
LARYNX.—Avellis' Syndrome	303
by Vertebral Ecchondrosis	304
EAR.—Surgery of the Labyrinth.—A Case of Acute Middle-Ear Suppuration complicated by Labyrinthine Fistula and Paralysis of the Abducens Nerve.—Serous Meningitis.—The Therapeutical Aspect of Acute Inflammations of the Middle Ear, with Reference to their	
various Etiology	305
Review—	
The Anæsthetic Technique for Operations on the Nose and Throat.—A. DE PRENDERVILLE	
	308
GUIDE TO ADVERTISEMENTS.	
GUIDE TO ADVERTISEMENTS.	
GUIDE TO ADVERTISEMENTS. Central London Throat and Ear Lewis, H. K	308
GUIDE TO ADVERTISEMENTS. Central London Throat and Ear Hospital viii Longmans, Green & Co	308 PAGE vi vi
GUIDE TO ADVERTISEMENTS. Central London Throat and Ear Hospital viii Chemical Works, The iii Maw, S., Son and Sons Lewis, H. K	308 PAGE vi vi ii
Central London Throat and Ear Hospital Lewis, H. K Longmans, Green & Co Chemical Works, The iii Maw, S., Son and Sons Davidson and Co viii Mayer and Meltzer Mayer and Meltzer Medical Supply Association Medical Supply Associatio	PAGE vi vi ii ii xi, xii
Central London Throat and Ear Hospital Lewis, H. K Longmans, Green & Co Chemical Works, The iii Maw, S., Son and Sons Davidson and Co viii Mayer and Meltzer Medical Supply Association Golden Square Throat Hospital x Parke, Davis & Co Parke, Davis & Co	PAGE Vi Vi ii Xi, Xii Vi iv
Central London Throat and Ear Hospital Lewis, H. K Longmans, Green & Co Chemical Works, The iii Maw, S., Son and Sons Davidson and Co viii Mayer and Meltzer Mayer and Meltzer Medical Supply Association Medical Supply Associatio	PAGE vi vi ii ii xi, xii

JUST PUBLISHED. With 124 Illustrations. Royal 8vo, price 25s.

THE DISEASES OF THE NOSE AND ITS ACCESSORY SINUSES.

By H. LAMBERT LACK, M.D.(Lond.), F.R.C.S.(Eng.),

Surgeon to the Throat Department, London Hospital; Surgeon to the Hospital for Diseases of the Throat, Golden Square; Lecturer on Diseases of the Throat, London Hospital Medical College (University of London).

LONGMANS, GREEN & CO., 39, PATERNOSTER ROW, LONDON, E.C.

PURULENT NASAL DISCHARGES:

THEIR DIAGNOSIS AND TREATMENT.

BY

HERBERT TILLEY, F.R.C.S., B.S.Lond.,

Surgeon for Diseases of the Ear, Nose, and Throat, University College Hospital, London; formerly Surgeon to the Golden Square Throat Hospital, London.

With 27 Illustrations. 118 pp. 4s.

H. K. LEWIS, 136, GOWER STREET, LONDON, W.C.

THE MEDICAL SUPPLY ASSOCIATION.

228-230, Gray's Inn Road, London, W.C.

Telephone: 2960 CENTRAL. Telegraphic Address: "GREVILLITE, LONDON."

SURGICAL INSTRUMENT MANUFACTURERS to

The Royal Infirmary, Edinburgh; The Royal Infirmary, Glasgow; Rotunda Hospital, Dublin; Royal Infirmary, Sheffield; University College Hospital, London; and many other Hospitals in Britain and the Colonies,

Also Contractors to H.M. Government, Local Government Board, Crown Agents for the Colonies, London County Council, &c., &c.

Branches at EDINBURGH, GLASGOW, DUBLIN, and SHEFFIELD.

Factory: 6-12, Holly Street, SHEFFIELD.

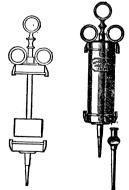

AN IMPROVED ASEPTIC SYRINGE

By WYATT WINGRAVE, M.D.,

Physician to the Central London Throat and Ear Hospital.

The defect of most piston and other Syringes which are filled through the nozzle is the great difficulty of keeping them "surgically" clean. This instrument, however, since its parts are made entirely of metal and readily separated, can be easily sterilised. Further, its makers have, at my suggestion, added a nozzle which, being detachable, not only enables the syringe to be filled without risk of contaminating its interior through an infected aperture, but also facilitates the cleaning of the nozzle itself, precautions of the utmost importance in aural treatment. This syringe is made in four sizes, viz. 1oz., 2oz., 3oz., 4oz., with nozzles of various sizes.

PRICE LIST POST FREE ON APPLICATION.