

Journal of Radiotherapy in Practice

Journal of Radiotherapy in Practice (2017)

16, 217–220 © Cambridge University Press 2017. This is an Open Access article, distributed under the terms of the Creative Commons Attribution licence (http://creativecommons.org/licenses/by/4.0/), which permits unrestricted re-use, distribution, and reproduction in any medium, provided the original work is properly cited. doi:10.1017/S1460396917000024

Case Study

Accupuncture-like transcutaneous electrical nerve stimulation therapy success using a commercially available unit 8 years post-radiation for xerostomia: a case report

Austin J. Iovoli, Anurag K. Singh

Department of Radiation Medicine, Roswell Park Cancer Institute, Buffalo, NY, USA

(Received 12 October 2016; revised 22 December 2016; accepted 24 December 2016; first published online 8 May 2017)

Abstract

Background: Accupuncture-like transcutaneous electrical nerve stimulation (ALTENS) therapy has been shown in prospective studies to be effective in the treatment of radiation-induced xerostomia. Those studies treated patients within 27 months from end of radiation with ALTENS delivered in the clinic using a Codetron unit. However, that unit is no longer produced and there is limited data on success of ALTENS when delivered at home.

Methods: A 50-year old man with xerostomia, 8 years post-radiation for T4N1 squamous cell carcinoma of the tonsillar fossa, was given ALTENS with a currently commercially available unit from Girish Surgical. He used the unit at home, 20 minutes daily for 8 weeks.

Results: After 8 weeks of ALTENS therapy the patient saw a reduction in the Self-Reported University of Michigan Xerostomia-Related Quality of Life Scale from 20 to 1.

Conclusion: This case report demonstrates (1) the Girish Surgical unit is effective, (2) self-administration of ALTENS in patients who cannot come to clinic regularly may be practical and (3) ALTENS can still offer durable benefit to patients even 8 years after chemoradiation therapy.

Keywords: Acupuncture-like transcutaneous electrical nerve stimulation; ALTENS; quality of life; radiation; xerostomia

INTRODUCTION

Xerostomia is a common toxicity associated with chemoradiation in the treatment of head and

Correspondence to: Dr Anurag K. Singh, Radiation Oncology Residency Program Director and Professor of Oncology, Radiation Oncology, Roswell Park Cancer Institute, Elm & Carlton Streets, Buffalo, NY 14263, USA, Tel: +1 716 845 1180, Fax: +1 716 845 7616. E-mail: anurag.singh@roswellpark.org

neck cancer. This occurs in the vast majority of patients treated with radiation to the head and neck as a result of damage to the salivary glands, causing hyposalivation and chronic oral dryness. Patients with xerostomia are at higher risk of oral infections and frequently experience problems with eating, speaking and swallowing. These effects are associated with an appreciable decrease in quality of life and long-term morbidity.

Currently approved treatment options are limited and not always effective. The most commonly used therapy is pilocarpine, which increases salivary flow in the major salivary glands by stimulating M3 muscarinic receptors, but is associated with significant adverse side effects. ^{2,3}

Acupuncture-like transcutaneous electrical nerve stimulation (ALTENS) treatment has emerged as a promising new modality to improve saliva production and related symptoms without the associated cholinergic side effects caused by sympathomimetic agents. 4-7 Reports generated from single and multi-institutional studies have demonstrated benefit in patients initiating ALTENS therapy within 3-27 months of completing chemoradiation. 4-7 In addition, a previous case report found ALTENS therapy to be effective in a patient 5 years removed from completion of chemoradiation.8 Unfortunately, the TENS unit produced by Codetron (Buffalo, NY, USA) used to conduct these studies is no longer manufactured. The treatment protocol for these patients also required them to receive therapy at a clinical centre twice weekly for 12 weeks. 4–7 A different TENS unit, produced by Girish Surgical (Mumbai, India) is available and in current production. This unit was purchased, instruction on its use was given to a patient in the clinic (Figure 1), and the unit was loaned to the patient for self-use at home. Self-administrated ALTENS therapy using a portable Girish Surgical TENS unit has not previously been evaluated.

CLINICAL HISTORY

A 50-year old male with a history of T4N1M0 squamous cell carcinoma of the tonsillar fossa underwent definitive treatment with chemoradiation. Radiation was delivered from 20 August 2007 through 8 October 2007 to the oropharynx, entire neck and supraclavicular region using intensity-modulated radiation therapy. A total dose of 7,500 cGy was delivered in 125 cGy fractions given twice daily, 5 days per week. Overall treatment time for these 60 fractions was 51 days. The patient tolerated treatment relatively well, however he developed trouble swallowing and xerostomia that persisted post-radiation. These

toxicities did not improve over the next 8 years of follow up.

ALTENS therapy is available to all patients free of charge at Roswell Park Cancer Institute (RPCI). This involves using a Codetron eight-channel TENS unit and requires the patient to travel to RPCI twice a week to receive therapy. As this patient lives over an hour from Buffalo and Codetron TENS units are no longer produced in the United States, an eight-channel TENS unit was purchased from Girish Surgical in India. The patient was taught how to self-administer ALTENS and then given the unit to carry out therapy at home for the duration of treatment. A single round of daily treatment was selfadministered for 8 weeks totalling 56 applications. Self-reported University of Michigan Xerostomia-Related Quality of Life Scale (XeQOLS) surveys⁸ were given at baseline and upon completion at 8 weeks to assess response and saw a reduction in score from 20 to 1. In addition, the patient reported improvements in salivary function and related symptoms that included 'being moist more frequently, having less food stuck to teeth, and less dryness upon waking up from sleep'. These benefits have been maintained since completion of therapy 6 months ago.

DISCUSSION

A series of studies have suggested that ALTENS may improve radiation-induced xerostomia. Wong et al.⁴ conducted a 46 patient, single institution, phase I–II trial demonstrating an ALTENS approach without invasive needles that improved whole saliva production and related symptoms in patients when initiated within 27 months of chemoradiation completion. The multi-institutional, 48 patient, phase II trial that followed showed similar efficacy with a positive treatment response in 86% of patients using the self-reported XeQOLS surveys to evaluate response at baseline and 6 months post-treatment.⁵ Eligibility for ALTENS was limited to those within 24 months of completing chemoradiation.⁵

In a 148 patient, phase III multi-institutional randomised study comparing ALTENS with pilocarpine therapy, Wong et al.⁶ found ALTENS

ALTENS TRAVEL UNIT INSTRUCTIONS

This guide is meant to assist with self-administering ALTENS treatment with a Roswell Park Cancer Institute traveling TENS unit. Make sure to follow all instructions carefully and to call the Radiation Medicine office if you experience problems. Treatment takes approximately 25 minutes, with 5 minutes needed for set-up and 20 minutes of nerve stimulation.

INSTRUCTIONS:

- 1. Plug in the power cord of the TENS machine, making sure to use the white outlet adapter.
- 2. Plug in the first seven electrodes into the machine. The eighth electrode is not used.
- 3. Attach the seven double-pads onto the designated locations on your body. These must remain on for the entire duration of treatment. (a) illustrates where each pad must be attached. Note that the pads on the upper leg are facing outwards while the pads on the lower leg face inwards.
- 4. Once the electrodes are plugged in and the pads are attached, the TENS machine can be turned on using the power switch located on the left side of the unit.
- 5. The settings MUST be set to a frequency of <u>2 Hz</u> and <u>BURST</u> mode as indicated in (b). Be careful not to set the unit onto sweep mode, as the stimulation can be uncomfortable at frequencies other than 2 Hz.
- 6. The first time administering treatment, turn each of the knobs above the electrodes to the right in order to increase the nerve stimulation. These should be set as high as possible <u>without</u> the stimulation feeling uncomfortable.
- 7. The final step is to set the timer to 20 minutes by repeatedly pressing the SET button. Once the timer goes down to zero, treatment is complete for the day. Turn the TENS unit off using the power switch. For best results, treatment is to be completed seven days a week for a minimum of eight weeks.

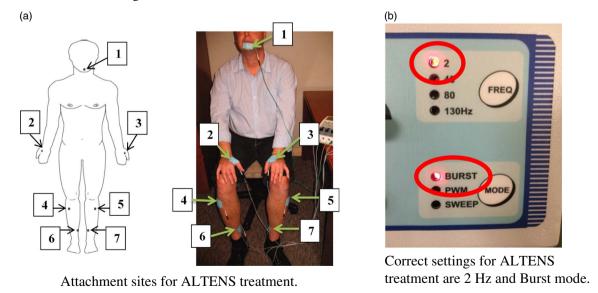

Figure 1. Patient accupuncture-like transcutaneous electrical nerve stimulation (ALTENS) self-administration instructions.

was just as efficacious as pilocarpine but produced significantly less grade 3 or less adverse events (20·8–61·6%). A secondary analysis of this study using the RTOG-modified University of Washington Head and Neck Symptom Score to assess overall health-related quality of life demonstrated consistently lower scores, indicating better function, for patients randomised to the ALTENS arm compared with those randomised to pilocarpine.⁷

Since the publication of these studies, 1 case report has reported the effectiveness of initiating ALTENS in a patient 5 years removed from completing chemoradiation. With the Codetron TENS unit no longer in production, it became necessary to find an alternative 8-channel TENS unit to be used with ALTENS therapy. There have been no current or previous studies evaluating the effectiveness of a Girish Surgical TENS unit with ALTENS therapy or examining the efficacy of having a patient self-administer treatment with a travelling unit.

As a result of these clinical studies of ALTENS and the current report, it may be of value to continue evaluating the effectiveness of the Girish Surgical unit as a suitable replacement for the Codetron unit and the efficacy of ALTENS therapy in patients suffering from radiationinduced xerostomia who have been postchemoradiation for an extended period of time. In addition, the possibility of allowing patients to self-administer treatment can be a practical solution to expanding ALTENS therapy to patients unable to come to clinic regularly. In this patient, we observed a compelling drop in XeQOLS score from 20 to 1 and the patient self-reported a noticeable improvement in symptoms. The Girish Surgical unit offers a promising replacement to the Codetron unit and has the potential to alleviate xerostomia symptoms in those well beyond postchemoradiation completion.

CONCLUSIONS

ALTENS has proven to be effective in alleviating symptoms of radiation-induced xerostomia, however the Codetron TENS unit used in these studies is no longer available. Our findings suggest

the Girish Surgical TENS unit is effective, self-administration of ALTENS in patients who cannot come to clinic regularly may be practical, and ALTENS can still offer durable benefit to patients even 8 years after chemoradiation completion. Self-administration of ALTENS has the further advantage that patients may continue it until they are satisfied with the response as opposed to some arbitrary limit on the number of treatments.

Acknowledgements

This initiative to expand ALTENS therapy could not have been done without the generous support of Roswell Park Cancer Institute and their staff in Radiation Medicine.

References

- Greenspan D. Xerostomia: diagnosis and management. Oncology (Williston Park) 1996; 10 (3 suppl): 7–11.
- Scarantino C, LeVeque F, Swann R S et al. Effect of pilocarpine during radiation therapy: results of RTOG 97-09, a phase III randomized study in head and neck cancer patients. J Support Oncol 2006; 4 (5): 252–258.
- 3. Chambers M S, Rosenthal D I, Weber R S. Radiation-induced xerostomia. Head Neck 2007; 29 (1): 58–63.
- 4. Wong R K W, Jones G W, Sagar S M et al. A Phase I–II study in the use of acupuncture-like transcutaneous nerve stimulation in the treatment of radiation-induced xerostomia in head-and-neck cancer patients treated with radical radiotherapy. Int J Radiat Oncol Biol Phys 2003; 57 (2): 472–480.
- Wong R K W, James J L, Sagar S M et al. Phase 2 results from Radiation Therapy Oncology Group Study 0537. Cancer 2012; 118 (17): 4244–4252.
- Wong R K W, Deshmukh S, Wyatt G et al. Acupuncturelike transcutaneous electrical nerve stimulation versus pilocarpine in treating radiation-induced xerostomia: results of RTOG 0537 phase 3 study. Int J Radiat Oncol Biol Phys 2015; 92 (2): 220–227.
- Wyatt G, Pugh S L, Wong R K W et al. Xerostomia healthrelated quality of life: NRG oncology RTOG 0537. Qual Life Res 2016; 25(9): 2323–2333.
- Henson B S, Inglehart M R, Eisbruch A, Ship J A. Preserved salivary output and xerostomia-related quality of life in head and neck cancer patients receiving parotidsparing radiotherapy. Oral Oncol 2001; 37 (1): 84–93.
- Patel-Yadav A, Singh A. Acupuncture-like transcutaneous nerve stimulation therapy success after 5 years postradiation-induced xerostomia: a case report. J Radiother Prac 2016; 15 (2): 215–217.