

Acta Genet Med Gemellol 45: 387-394 (1996) © 1996 by The Mendel Institute

Prenatal Ultrasound Diagnosis of Cystic Hygroma Occurring in Twin Pregnancies

W. Malinowski¹, I. Biskup²

¹Gynecology and Obstetrics Department, Kutno Hospital, Kutno, Poland; ²Gynecology and Obstetrics Department, Schwaz Hospital, Schwaz, Austria

Abstract. Our study reports five cases of prenatal ultrasound diagnosis of nuchal cystic hygroma and early diagnosis for both fetus and mother.

We observed that nuchal cystic hygroma is frequently associated to cytogenetic abnormalities, congenital structural anomalities and non-immune hydrops fetus universalis.

Key words: Cystic hygroma, Nonimmune hydrops fetus universalis, Prenatal ultrasound diagnosis

INTRODUCTION

The soft tissue of the neck in a fetus is rather difficult to examine in prenatal ultrasonography. This results from the fact that the fetal neck is only a small fragment of its body, and its bent position in the uteral cavity makes the clear picture even more difficult to obtain [Fig. 1]. On the other hand any developmental anomalies present in this region can be seen in USG relatively well because of their fairly big sizes. The developmental malformation which is most often observed and diagnosed ultrasonographically in this region is cystic hygroma [7, 14, 19].

METHOD

Between 1986 and 1994, 5 cases of cystic hygroma were recognized in a prenatal ultrasonographic examination at the Department of Obstetrics and Gynecology of Kutno Regional Hospital. In all the cases the initial USG diagnosis was confirmed in postpartum examinations of the newborns.

The ultrasonographic diagnosis was performed using a B and K Medical 3535 with a 3.5 MHz convex probe.

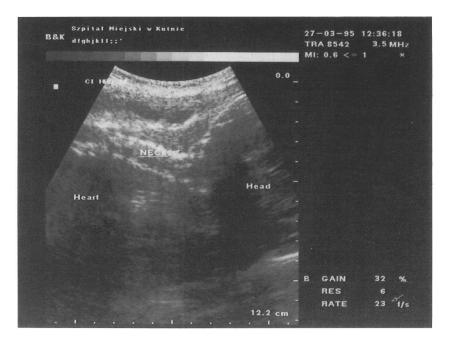

Fig. 1 - Fetal cervical tissue - normal picture.

DISCUSSION

Cystic hygroma is a congenital abnormality of the lymphatic system, usually observed in the fetal nape [3]. Ethiologically the abnormality is believed to result from primary absence or secondary atrophy of connections between the cervical lymph node and the venous system at level of the internal jugular vein, or with the main lymphatic vessel [4, 9, 18]. In consequence the lymph node cannot void, and the collected lymph creates a thin-walled multilocular cystomaous formation in the subcutaneous tissue of the fetal nape [Fig. 2, 3]. The size of this malformation can vary considerably ranging from a small edema of the subcutaneous tissue in the lower part of the fetus's nape to a large cyst spanning from the cranial basis to the lumbar region [11]. The accumulation of serous protein in the cast can be so big that it may result in its deficiency in the circulatory system, and consequently the non-immunological fetal hydrops to develop [11], [Fig. 4]. The collateral circulation between the lymph node and the internal jugular vein, which sometimes builds up can empty the cyst and even make it disappear completely [6, 10].

In the first trimester of pregnancy, cystic hygroma is the most frequently recognized developmental malformation of a fetus observed in screening ultrasonographic examinations [7, 14]. Part of cases are probably undiagnosed because changes, characteristic for a cyst, are not always fully developed at the time. The only early sign, can be the thickening of the tissue in fetus's lower nape with a clear, more than 2 - 3 mm, hypoechogenic area space which separates the skin line from the other tissue of the fetal neck

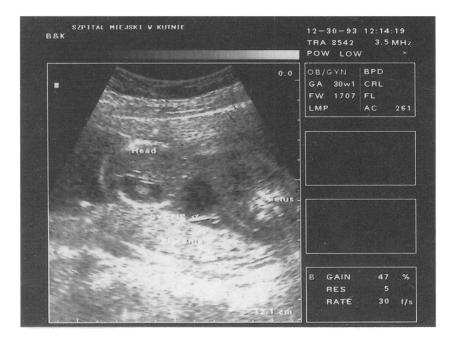

Prenatal Ultrasound Diagnosis of Cystic Hygroma 389

Fig. 2 - Monolocular fetal cystic hygroma.

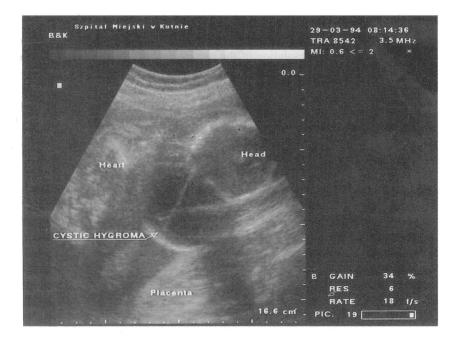

Fig. 3 - Multilocular fetal cystic hygroma.

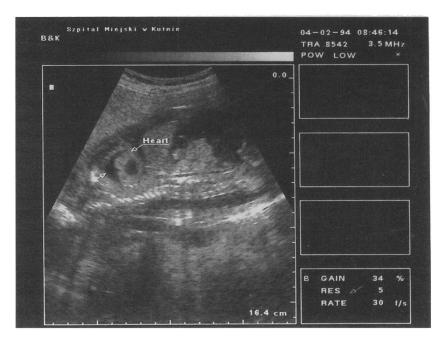

Fig. 4 - Fetal hydrops. Free fluid in abdominal cavity and pericardial sac.

[6, 11, 18]. In case of doubt, it is advisable to re-examine it ultrasonographically after 3 - 4 weeks. Such an examination should be done in order to diagnose decisively and also to assess whether the lesion progresses or regresses. It may also be helpful to use transvaginal probe since the high resolution of the picture enables the tissue to be examined to the smallest detail and, consequently the diagnose to be more precise. The optimal time for USG diagnosis of cystic hygroma seems the end of the first and the beginning of the second trimester of gestation. This is the time when cystic hygroma becomes either a clear hypoechogenic space [> 6 mm thick] or a mono/multilocular cystomatous formation in the posterior or posterolateral parts of the fetus's neck [8, 14]. The visualized formation characteristically touches the unchanged osseous system of the fetus's skull and spine [11], [Fig. 2]. Cystic hygroma is often accompanied by hydramnion and fetal hydrops [19].

The differential ultrasonographic diagnosis of cystic hygroma must also include [11, 16, 19].

- 1. cerebromyelocele;
- 2. cervical cystic teratoma;
- 3. branchial cleft cyst;
- 4. angiomas;
- 5. mesenchymal sarcoma;
- 6. thickening of the subcutaneous tissue of the nape often observed in fetal hydrops or 21st chromosome trisomy;

- 7. second amniotic sac in vanishing twin syndrome;
- 8. amniotic membrane is not connected with chorion-when the examination is done before the 12th week of gestation.

In the differential examination it is important to recognize the characteristic features of cystic hygroma which are different from those of other craniocervical pathologies [11]. They are:

- 1. a tumour in the posterior or posterolateral parts of the fetus's neck;
- 2. a cyst touching the unchanged osseous structure of the fetus's skull and spine;
- 3. unchanging localization of the formation in relation to the fetus's head;
- 4. no other solid elements inside the cyst-except for possible partitions.

The differential ultrasonographic diagnosis can be helped by stimulating a fetus to move while observing how the examined structure behaves in relation to the fetus's neck; and by repeating the examination after 3-4 weeks.

The prognosis for fetuses with cervical cystic hygroma is very poor. Most of them – 72.7% – have chromosomal abnormalities, about 60% of them are affected by Turner's syndrome – 45, XO – [1, 2]. In other cases they present trisomies of 13th, 18th, 21st and 22nd chromosomes, and Nonnan's, Cummings' and Rooberts' sindromes [4, 9, 11, 13, 15, 17, 19]. Among other, nonchromosomal malformations which accompany cystic hygroma, congenital heart disease has been diagnosed in 48% of cases and urinary system malformations in 19% [1, 2, 4, 8, 12, 13]. Also in 40%-60% of cases, fetal hydrops developed during the pregnancy [2, 12]. Of 44 pregnancies with cystic hygroma, Cohen et al. [5] had only 3 cases – 7% – of children born alive and only 2 of them had no other malformations and chromosomal defects. The observations presented by Johnson et al. [11] are interesting and of considerable prognostic value. They wrote that when cystic

| 1st trimester of gestation | hypoechogenic space, over 2 mm thick, in the nuchal region of the fetus |
|----------------------------|---|
| 2nd trimester of gestation | hypoechogenic space, over 6 mm thick, or cystomatous formation |

| Table 1 - | USG exponents | of cervical | cystic | hygroma |
|-----------|---------------|-------------|--------|---------|
|-----------|---------------|-------------|--------|---------|

| Table 2 - USG exponents of | f risk degree for fett | tuses with cervical cystic hygromatics and the second second second second second second second second second s | 1 |
|----------------------------|------------------------|---|---|
|----------------------------|------------------------|---|---|

| Lesion/Risk | High | Lower |
|---------------------------------------|---------------|---------------|
| cyst | multilocular | monolocular |
| time of appearance | 2nd trimester | 1st trimester |
| lesion size | large | small |
| fetal hydrops | present | absent |
| malformations and chromosomal defects | present | absent |

392 W. Malinowski et al.

hygroma developed in the first trimester, the cytogenetic examinations revealed that 39.7% of fetuses were phenotypically normal, and what is more important the lesion regressed spontaneously after 4 - 6 weeks. But when the signs appeared in the second trimester, the percentage of normally developing fetuses was only 25.4%. According to the literature [1, 4, 5, 11], the rate of surviving fetuses with cervical cystic hygroma is from 0 to 7% of all cases. This is the consequence not only of cystic hygroma being concomitant with severe chromosomal defects and malformations but of complications caused by fetal hydrops and prematurity resulting from hydramnion. Among the cases which we observed, 2 were miscarried in the 9th and 14th weeks of gestation, and in 3 the fetuses died intrauterinally between the 30th and 33 rd weeks of gestation.

The negative prognosis for fetuses with cystic hygroma particularly depends on the following factors:

- 1. multilocular cyst;
- 2. cyst of a considerable size;
- 3. lesion does not develop until the second trimester;
- 4. concomitant other malformations and chromosomal defects;
- 5. non-immunological fetal hydrops.

In each case of a pregnancy with diagnosed cervical cystic hygroma of the fetus a cytogenetic examination should be done and in especially unfavourable situations pregnancy early termination – [2nd trimester] – should be considered.

How much a pregnant woman is endangered depends on how important the lesion of the fetus is. A large cyst may lead to the cephalopelvic disproportion. In our experience there was a case of a fetus that was born dead with a large -9 cm – multilocular cervical cyst [Fig. 5]. Probably on the way to hospital the mother's uterus body reptured extensively and the womb had to be surgically removed. Thus the possibility of elective cesarean section has to be considered even when the fetus with cystic hygroma had died intrauterinely before. Such procedure seems justified because of frequent cephalopelvic disproportion and high risk for a parturient if the delivery were through natural passages.

At last we woud like to present an example of cystic hygroma which occurs in a twin pregnancy [Fig. 6] from our twin study photocollection.

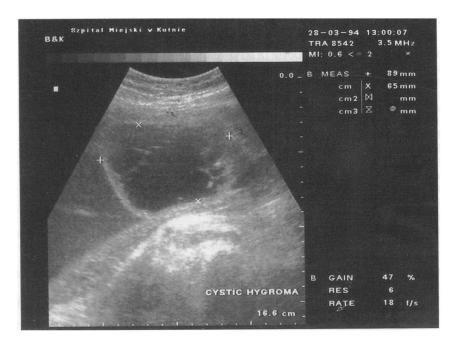

Prenatal Ultrasound Diagnosis of Cystic Hygroma 393

Fig. 5 - Large [9×6 cm] multilocular fetal cystic hygroma being an obstacle of labour.

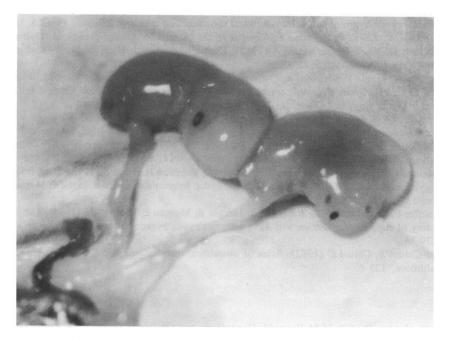

Fig. 6 - Cystic hygroma in twin pregnancy from our twin study photocollection.

394 W. Malinowski et al.

REFERENCES

- 1. Abramowicz JC, Warsof SL, Doyle DL (1989): Congenital cystic hygroma of the neck diagnosed prenatally: outcome with normal and abnormal karyotype. Prenat Diagn 9: 321-7.
- 2. Azar G, Snijders RJ, Gosden CM, Nicolaides KH (1991): Fetal nuchal cystic hygromata: associated malformations and chromosomal defects. Fetal Diagn Ther; 6: 46-57.
- 3. Benacerraf BR (1987): Prenatal sonographic diagnosis of isolated congenital cystic hygroma. J Ultrasound med 6, 63-6.
- Chervenak FA, Isaacson G, Blakemore KJ, Breg RW, Hobbins JC, Berkovitz RL, Tortora M, Mayden K, Mahoney MJ (1983): Fetal cystic hygroma cause and natural history. N Engl L Med 309, 822-5.
- 5. Cohen MM, Schwartz S, Schwartz MF, Blitzer MG, Raffel LJ, Mullins-Keene CL, Sun CCJ, Blakemore KJ (1989): Antanatal detection of cystic higroma. Obstet Gynecol Surv 44: 481-9.
- 6. Cullen MT, Gabrielli S, Green JJ (1990): Diagnosis and significance of cystic hygroma in the firsth trimester. Prenat Diagn 10: 643-51.
- 7. Cullen MT, Green J, Whetham J, Salafia C, Gabrielli S, Hobbins JC (1990): Transvaginal ultrasonographic detection of congenital anomalies in the first trimester. Am J Obstet Gynecol 163: 466-76.
- 8. Garden AS, Benzie RJ, Miskin M, Gardner HA (1986): Fetal cystic hygroma colli: antenatal diagnosis, significance, and management. Am J Obstet Gynecol 154: 221-5.
- 9. Graham JM, Stephens TD, Shepard TH (1983): Nuchal cystic hygroma in a fetus with previable fetuses. Am J Med Genet 15, 163-7.
- 10. Gustavii B, Edvall H (1984): First-trimester diagnosis of cystic nuchal hygroma. Acta Obstet Gynecol Scand 63, 377-8.
- Johnsos MP, Johnsos A, Holzgreve W, Isada NB, Wapner RJ, Treadwell MC, Heeger S, Evans MI (1993): First-trimester simple hygroma: Cause and outcome. Am J Obstet Gynecol 168: 156-61.
- 12. Langer JC, Fitzgerald PG, Desa D, Filly RA, Golbus MS, Adzick NS, Harrison MR (1990): Cervical cystic hygroma in the fetus: clinical spectrum and outcome. J Pediatr Surg 25: 58-62.
- Marchese C, Savin F, Dragone E, Carozzi F, De Marchi M, Campogrande M, Dolfin GC, Pagliano G, Viora E, Carbonara A (1985): Cystic hygroma: prenatal diagnosis and genetic counseling. Prenat Diagn 5: 221-7.
- Monaco A, Vavala V, Scribanti A, Crestani G, Garizio M, Ottino S, Torello Viera M, Brustia R, Meli D (1993): Cystic hygroma; actual knowledge and personal experience. Current Investigations in Gynecology and Obstetrics. The Parthenon Publishing Group 609-14.
- 15. Nicolaides KH, Azar G, Byrne D, Mansur C, Marks K (1992): Fetal nuchal traslucency: ultrasound screeing for chromosomal defects in first trimester pregnancies. BMJ 304: 867-9.
- 16. Nicolaides KH, Shawwa L, Brizot M, Snijders R (1993): Ultrasonographically detectable markers of fetal chromosomal defects. Ultrasound Obstet Gynecol 3: 56-69.
- 17. Shulman LP, Emerson DS, Felker RE, Phillips OP, Simpson JL, Elias S (1992): High frequency of cytogenetic abnormalities in fetuses with cystic hygroma diagnosed in the first trimester. Obstet Gynecol 80: 80-2.
- 18. Trauffer PM, Anderson CE, Johnsosn A, Heeger S, Morgan P, Wapner RJ (1994): The natural history of euploid pregnancies with first-trimester cystic hygromas. Am J Obstet Gynecol 170: 1279-84.
- 19. Yiu-Chiu VS, Chiu LC (1982): Atlas of obstetrical ultrasonography. University Park Press. Baltimore, 125-6.

Correspondence: Dr. Witold Malinowski, Gynecology and Obstetrics Department, Kutno Hospital, Kutno, Poland.