## Canadian Journal of Neurological Sciences Journal Canadien des Sciences Neurologiques

#### **Review Article**

### Advances in Cerebral Small Vessel Disease: Sandra E. Black Lecture to the Canadian Neurological Sciences Federation

Eric E. Smith @

Department of Clinical Neurosciences, Radiology and Community Health Sciences, University of Calgary, Calgary, AB, Canada

**ABSTRACT:** Cerebral small vessel diseases (CSVDs) are among the most common age-related pathologies of the brain. Arteriolosclerosis and cerebral amyloid angiopathy (CAA) are the most common CSVDs. In addition to causing stroke and dementia, CSVDs can have diverse covert radiological manifestations on computed tomography and magnetic resonance imaging including lacunes, T2-weighted white matter hyperintensities, increased density of visible perivascular spaces, microbleeds and cortical superficial siderosis. Because they cannot be visualized directly, research on the pathophysiology of CSVD has been difficult. However, advances in quantitative imaging methods, including physiological imaging such as measurement of cerebrovascular reactivity and increased vascular permeability, are beginning to allow investigation of the early effects of CSVD in living people. Furthermore, genomics, metabolomics and proteomics have the potential to illuminate previously unrecognized pathways to CSVD that could be important targets for new clinical trials.

**RÉSUMÉ :** Avancées de la science en lien avec les maladies des petits vaisseaux cérébraux : un cours de Sandra E. Black destiné à la Fédération des sciences neurologiques du Canada. Les maladies des petits vaisseaux cérébraux (MPVC) font partie des pathologies cérébrales liées à l'âge les plus courantes. À cet égard, l'artériosclérose et l'angiopathie amyloïde cérébrale (AAC) sont les MPVC les plus courantes. En plus de provoquer des AVC et la démence, les MPVC peuvent sous-tendre diverses manifestations radiologiques cachées dans le cadre d'examens de tomodensitométrie et d'IRM, notamment des lacunes, des hyper-intensités de la substance blanche en pondération T2, une densité accrue des espaces périvasculaires visibles, des micro-saignements ainsi qu'une sidérose corticale superficielle. Parce que ces manifestations ne peuvent pas être visualisées directement, la recherche sur la physiopathologie des MPVC s'est avérée difficile. Cela dit, les progrès des méthodes d'imagerie quantitative, y compris l'imagerie physiologique grâce à laquelle on peut mesurer la réactivité vasculaire cérébrale et l'augmentation de la perméabilité vasculaire, permettent désormais d'étudier les effets précoces des MPVC chez des personnes vivantes. En outre, la génomique, la métabolomique et la protéomique ont le potentiel de mettre en lumière les mécanismes des MPVC précédemment méconnus, lesquels pourraient constituer des cibles d'importance lors de nouveaux essais cliniques.

Keywords: cerebrovascular disease; dementia; vascular dementia

(Received 15 October 2023; final revisions submitted 5 February 2024; date of acceptance 10 February 2024)

#### Introduction

Cerebral small vessel disease (CSVD), defined as pathology of the small-sized (generally less than 500 micron diameter) arteries and veins, becomes extremely common with aging. CSVD has been linked to risk for ischemia, hemorrhage, white matter demyelination, perivascular space enlargement and brain atrophy. It is an important cause of stroke, but even more importantly it is the second most common cause of dementia. In this review, I will describe the main types of CSVD, their diverse clinical consequences, their radiological manifestations and new pathophysiological targets for treatment.

#### **Types of CSVD**

Pantoni proposed that there are six subtypes of CSVD that can classified based on arterial and venous wall pathology (Table 1).<sup>1</sup>

The most common CSVD pathology is arteriolosclerosis. Its prevalence increases with aging, hypertension and other vascular risk factors.<sup>4</sup> The molecular steps that mediate arteriolosclerosis are poorly understood, warranting more investigation.

Cerebral amyloid angiopathy (CAA) caused by accumulation of amyloid in the media and adventitia of small arteries of the brain and leptomeninges.<sup>5</sup> Although several types of amyloid can cause CAA, the only common, age-related, sporadic aggregate is beta-amyloid.<sup>6</sup> Beta-amyloid is formed by aggregation of abeta peptides derived from proteolytic cleavage of the amyloid precursor protein. CAA is a cousin of Alzheimer's disease (AD), which is caused by aggregation of beta-amyloid in the brain parenchyma in neuritic plaques.<sup>7</sup> Although neuritic plaques usually accompany CAA,<sup>7</sup> most patients diagnosed with CAA-related hemorrhagic stroke do not have dementia. A study using the Informant Questionnaire on Cognitive Decline in the Elderly to diagnose pre-stroke cognitive

Corresponding author: E. E. Smith; Email: eesmith@ucalgary.ca

Cite this article: Smith EE. Advances in Cerebral Small Vessel Disease: Sandra E. Black Lecture to the Canadian Neurological Sciences Federation. The Canadian Journal of Neurological Sciences, https://doi.org/10.1017/cjn.2024.26

© The Author(s), 2024. Published by Cambridge University Press on behalf of Canadian Neurological Sciences Federation. This is an Open Access article, distributed under the terms of the Creative Commons Attribution licence (http://creativecommons.org/licenses/by/4.0/), which permits unrestricted re-use, distribution and reproduction, provided the original article is properly cited.

Table 1. Types of cerebral small vessel disease

Arteriolosclerosis				
Sporadic and hereditary cerebral amyloid angiopathy				
Genetic cerebral small vessel diseases				
Inflammatory and immunologically mediated, including vasculitis				
Venous collagenosis				
Other: e.g., post-radiation angiopathy				

impairment found that only 10 out of 49 patients with CAA-related ICH were significantly impaired.<sup>8</sup> However, many survivors of CAA-related ICH have mild cognitive impairment,<sup>9</sup> and they are at risk of transitioning to dementia.<sup>10,11</sup> A study found that decreased cerebrovascular reactivity and white matter damage accounted mediated about half of the risk for impairment in CAA;<sup>12</sup> the other half was not accounted for and could be mediated by concomitant AD.

Pathologies of small veins and venules have received much less attention than arterial pathologies but may also be important. Venous collagenosis is defined as thickening of the walls of cerebral venules and small veins by collagen deposition. It is hypothesized to cause impaired vascular drainage resulting in increased periventricular tissue water content, visible as white matter hyperintensity (WMH) on T2-weighted MRI. Unfortunately, it is difficult to diagnose accurately during life because WMH are nonspecific, are associated with arterial pathology as well, and the veins affected by collagenosis are too small to be visualized. More research is needed, including prospective community-based studies with autopsy, on the associations of venous collagenosis with brain injury and dysfunction, and its clinical correlates.

It is important to recognize that infarction in the perfusion territory of a small artery is not synonymous with cerebral small vessel disease. Infarction can also result from embolism or thrombosis on an atheromatous plaque in the parent artery (also termed branch atheromatous disease). <sup>14</sup>

#### **Clinical manifestations of CSVD**

CSVD can cause ischemic stroke due to small vessel occlusion, intracerebral hemorrhage, or atraumatic convexity subarachnoid hemorrhage. Overall, CSVD causes about 25% of all ischemic strokes<sup>15</sup> and more than 90% of intracerebral hemorrhages.<sup>16</sup> However, the greatest impact of CSVD is on age-related cognitive, behavioral and gait decline in the absence of overt clinical stroke. Autopsy studies show that CSVD is present in the brains of 75% of people with dementia, 17 often in conjunction with other agerelated pathologies such as AD. 18 CSVD accounts for about 25% of the risk for dementia, making it the second most common cause of dementia after AD.3 CAA and AD are related and occur together more often than by chance, while arteriolosclerosis and AD are not associated with each other. 19 In community-based autopsy studies the severity of amyloid plaques is not correlated with the severity of arteriolosclerosis. 19 However, when both AD and cerebral small disease are present together their combined adverse effects on cognition are substantial.<sup>20</sup>

#### Radiological diagnosis of CSVD

Only the very largest of the small arteries, the lenticulostriate branches arising from the middle cerebral artery, can be visualized directly on MRI and, even then, only at high field strength. Consequently, CSVD must be diagnosed during life based on indirect evidence. Because the clinical symptoms of CSVD – stroke, cognitive and behavioral decline, and slowed gait – are nonspecific and have other causes, the diagnosis of CSVD rests on characteristic patterns of tissue injury demonstrated by neuroimaging.

The Standards for Reporting Vascular Changes on Neuroimaging provide consensus terms and definitions for vascular brain changes caused by CSVD (Fig. 1).<sup>2</sup> The most widely recognized lesions, which would typically be reported by radiologists on routine clinical imaging, are lacunes, white matter hyperintensities, microbleeds and cortical superficial siderosis. In most cases, no alternative cause of these lesions (Fig. 1) can be identified, and therefore they are presumed to be caused by CSVD. CSVD may also be diagnosed based on the occurrence of

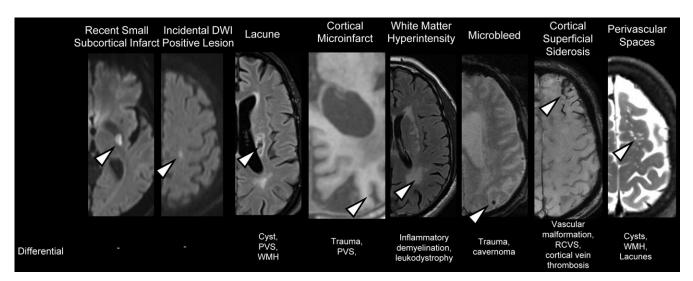

Figure 1. CSVD lesion types. Terms and definitions of these lesions can be found in the updated standards for reporting vascular changes on neuroimaging. PCSD = cerebral small vessel disease; DWI = diffusion-weighted imaging; PVS = perivascular space; RCVS = reversible cerebral vasoconstriction syndrome; WMH = white matter hyperintensity.

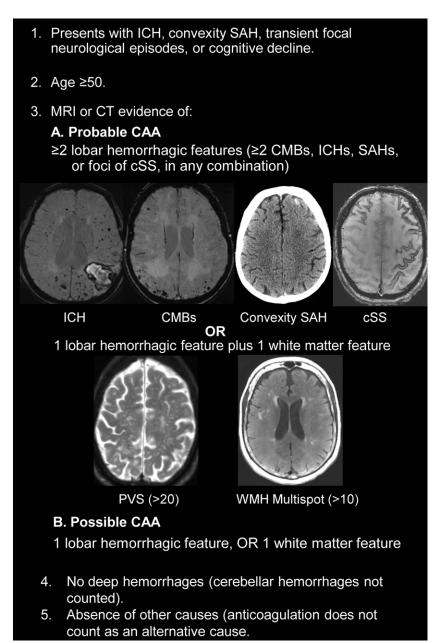

**Figure 2.** Boston criteria version 2.0. The criteria have been validated against neuropathological evidence of CAA, and in an external validation cohort had sensitivity of 80% and specificity of 82%. CAA = cerebral amyloid angiopathy; CT = computed tomography; CMB: cerebral microbleed; cSS = cortical superficial siderosis; ICH = intracerebral hemorrhage; MRI = magnetic resonance imaging; PVS = perivascular space; SAH = subarachnoid hemorrhage; WMH = white matter hyperintensity.

intracerebral hemorrhage or atraumatic convexity subarachnoid hemorrhage, after other competing causes (e.g., vascular malformations) have been investigated and excluded.

The Boston Criteria (Fig. 2) can be used to diagnose CAA based on characteristic patterns of hemorrhagic lesions and white matter features in patients with lobar ICH, cognitive decline, or CAA-related transient focal neurological episodes.<sup>5</sup> The criteria were recently re-derived to make a version '2.0' and validated against neuropathology. The Boston Criteria 2.0 have good sensitivity and specificity (80% and 82%, respectively). Diagnostic accuracy against brain autopsy, the gold standard for CAA diagnosis is even higher in patients presenting with lobar ICH (sensitivity 90%, specificity 93%), probably because ICHs begin to occur at more severe stages of CAA. In contrast, in patients presenting with non-hemorrhagic manifestations of CAA the sensitivity of the Boston

Criteria 2.0 is lower (55%), indicating that in this setting some patients who do not meet criteria nonetheless have CAA. This is probably because they have milder stage CAA, prior to the onset of the hemorrhagic features that are used for CAA diagnosis. In all scenarios in which the criteria were derived (lobar ICH, convexity SAH, cognitive decline, or TFNE) the criteria have a positive predictive value greater than 90%; *i.e.*, patients meeting criteria are highly likely to have pathological evidence of CAA. However, caution is needed when extrapolating the criteria to persons without neurological symptoms as there are limited pathology data, and the positive predictive value is probably lower. For patients with lobar ICH who do not have an MRI, the computed tomography (CT)-based modified Edinburgh criteria can be used to rule in or rule out CAA with reasonable certainty in many patients.<sup>22</sup>

	Lacune	CMI	DWI +	WMH	PVS	CMB	cSS
		2			5		13
50-59	3-5%	-	~0%	1%	1%	10%	-
60-69	5-10%	-	1 2 1 50/	1-4%	5-7%	15-17%	0.40/
70-79	10-20%	6-11%	1.2-1.5%	6-14%	20-25%	25-35%	0.4%
80+	20-30%	-	-	19%	40-60%	35-45%	-

**Figure 3.** Prevalence of cerebral small vessel disease lesions by age decade. Because there are no meta-analyses, the prevalences shown here are approximate and are based on extrapolations from representative population-based studies. 62-67 For WMH the prevalence of beginning confluent or confluent WMH, equivalent to Fazekas grade 2 or 3, is provided. For PVS, the prevalence of grade 3 or 4 PVS according to the Wardlaw scale is provided. CMI = cortical microinfarct, cSS = cortical superficial siderosis, DWI+ = incidental DWI positive lesion detected on magnetic resonance imaging without symptoms, PVS = perivascular space, WMH = white matter hyperintensity.

#### Prevalence of CSVD lesions on neuroimaging with aging

The prevalence of CSVD lesions increases dramatically with aging (Fig. 3). Covert (*i.e.*, clinically unrecognized) CSVD is the most common incidental finding on brain imaging in the elderly.<sup>23</sup> These lesions are not benign. Covert infarcts and WMH, in particular, have been associated with increased future risk for stroke and dementia, controlling for vascular risk factors and prior history of symptomatic stroke.<sup>24</sup> The relevance for routine clinical practice was recently demonstrated by a study that analyzed electronic health records from a large health maintenance organization and showed that patients with brain infarcts or WMH reported on their CT or MRI scans had 1.8–3.0 times higher risk for future stroke and 1.2–2.9 times higher risk for future dementia, adjusting for age and vascular risk factors.<sup>25,26</sup>

#### Vascular and tissue consequences of CSVD

A more comprehensive picture of the evolution of CSVD is emerging, informed by epidemiological, physiological and quantitative neuroimaging studies, complemented by an enhanced understanding of the diversity of the neurovasculome and integrative multi-omic studies (Table 2).

In the most common form of CSVD, arteriolosclerosis results from collagen depositionin the vessel media in response to different types of insults, most commonly chronic hypertension. These histopathological changes are accompanied by disrupted functioning of the cells of the neurovasculome i.e., the multiple cell types that comprise the vascular tissues of the brain including endothelium, smooth muscle cells and pericytes.<sup>27</sup> These vascular cells are in very close proximity to the other cells of the neurovascular unit: astrocytes, neurons and microglia. Indeed, the pericytes and vascular smooth muscle cells are in direct contact with astrocytic end feet, which envelope the small vessels from the level of the penetrating arterioles to the ascending venules. Consequently, in addition to being a conduit for blood flow and maintaining hemostasis, the neurovasculome has been implicated in critical roles for trophic support of the neurovascular unit, immune cell trafficking and clearance of wastes.<sup>27</sup>

Quantitative neuroimaging has improved our understanding of early vascular dysfunction in CSVD. Alteration in cerebrovascular

**Table 2.** Selected advanced research methods for investigating cerebral small vessel disease

Imaging of early tissue changes	Diffusion imaging <sup>2</sup>
	Myelin water imaging <sup>56</sup>
Imaging of neurovascular unit function	Blood-brain barrier permeability <sup>31</sup>
	Cerebrovascular reactivity <sup>57</sup>
	Cerebral blood flow <sup>58</sup>
Neurovasculome phenotyping	Single cell RNA sequencing <sup>27</sup>
Integrative -omics	Genomic <sup>59</sup>
	Epigenomic <sup>38</sup>
	Metabolomic <sup>40</sup>
New analytics and designs	Mendelian randomization <sup>60</sup>
	Consensus best trial methods <sup>61</sup>

reactivity is a measurable consequence of CSVD in living persons, occurs in both arteriolosclerosis<sup>28</sup> and CAA<sup>29</sup>, and is probably an early consequence.<sup>30</sup> Increased permeability of the blood brain barrier is another functional consequence that probably occurs at an early stage.<sup>31</sup> From there, tissue damage proceeds along two main pathways: increased permeability and hemorrhaging, and altered blood delivery and thrombosis.<sup>32</sup>

Insights into the time course and progression of CSVD have come from rare monogenic disorders. By studying presymptomatic mutation carriers the early stages of CSVD development, prior to symptoms, can be investigated. These studies suggest that CSVD may evolve over 1–3 decades, with a long prodromal phase followed by late clinical manifestations. In cerebral autosomal dominant arteriopathy with subcortical ischemic leukoencephalopathy, migraine headaches typically being in the 20s or 30s, small subcortical infarcts in the 50s and vascular dementia in the 60s (Fig. 4).<sup>33</sup> Radiological manifestations of WMH begin even before any symptoms. In CAA, progression is proposed to occur in four stages, starting with asymptomatic vascular beta-amyloid

# CADASIL Acute Lacunar Infarct WMH Mean age 25 Migraine Mean age 30 Migraine Mean age 49 Wascular Dementia Mean Age 65

#### **Hereditary Cerebral Amyloid Angiopathy**

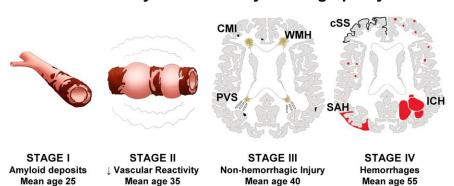

deposition (Fig. 4).<sup>34</sup> Hemorrhaging, which is the foundation of the diagnosis of probable CAA during life, occurs only in the last stage.

It is tempting to posit that individuals with CSVD, hereditary or sporadic, progress in an orderly fashion through the different stages. However, clinical experience shows that there is variability in the order and progression of lesions, both across individuals and within the same brain within the same individual. For example, some people present with a single small subcortical infarct without WMH, some have microbleeds without other CSVD lesions and so on. This heterogenous progression of CSVD contrasts with the more orderly temporal and spatial evolution of some of the common neurodegenerative diseases of aging such as AD and Parkinson's disease.

#### New clues to CSVD progression from multi-omics studies

The molecular basis of CSVD remains poorly understood. Gaining more understanding will be key to developing new therapeutic strategies.

Probably the least well understood lesion type is WMH. Radiologically, the appearance of WMH is nonspecific and simply indicates increased concentration of water in the affected voxels, either because the water content has increased or the non-water content has decreased (e.g. from loss of cells, axons, or myelin). Histopathologically, the main correlate is loss of myelin. It is possible that there are multiple pathways to WMH, and that the pathogenesis of WMH varies across CSVDs or stages within a single CSVD. A little recognized fact, with important implications, is that vascular risk factors account for less than 15% of the variation in WMH volume. (By contrast, vascular risk factors

Figure 4. Progression of monogenic cerebral small vessel diseases. By studying mutation carriers before they develop symptoms, the pre-symptomatic and symptomatic phases of cerebral autosomal dominant arteriopathy with subcortical leukoencephalopathy (CADASIL) and Dutch-type hereditary CAA have been elucidated. In both monogenic diseases, asymptomatic radiological changes precede the onset of clinical symptoms by as much as 20-30 years. Sporadic agerelated cerebral small vessel disease may have a similar lag time between disease onset and clinical symptoms, based on general population studies showing that MRI signs of covert cerebral small vessel disease begin to emerge in some persons in their 40s.<sup>62</sup> CMI = cortical microinfarct, cSS = cortical superficial siderosis, ICH =  $\frac{1}{2}$ intracerebral hemorrhage, PVS = perivascular space, SAH = subarachnoid hemorrhage, TIA = transient ischemic attack, WMH = white matter hyperintensity.

account for 70% of the variation in atherosclerosis burden).<sup>36</sup> This strongly suggests a role for factors that are not yet discovered.

Clues to the origin of WMH are beginning to be found via large scale genomic, proteomic and metabolomic studies. WMH volume is highly heritable (more than 50%), suggesting that analysis of genetic variation may be fruitful. In the largest integrative genomic, transcriptomic, epigenetic and proteomic analysis to date, researchers of the NeuroCHARGE consortium identified two families of expressed genes that contributed to WMH variation: one family comprised genes related to vessel function (extracellular matrix organization, immune cytokine signaling, G-protein coupled receptor binding and smooth muscle contraction) and another family comprised genes involved in lipoprotein metabolism.<sup>38</sup> Additional work using metabolomics has identified alterations in metabolites related to cell membrane and myelin components, further implicating myelin loss and repair as key processes in pathogenesis of WMH. 39-41 These promising avenues of research should be pursued, with the goal of identifying processes targetable by drugs.

#### **Targets for CSVD treatment**

There is little evidence to guide treatment of CSVD, with few trials. A guideline committee of the European Stroke Organization could make only one strong recommendation, for controlling blood pressure.  $^{42}$ 

Many fundamental questions, such as whether aspirin should be given to patients with an incidentally discovered covert lacune, have not been answered. Controlling blood pressure is probably helpful, as demonstrated by an MRI substudy of the SPRINT trial which showed that intensive blood pressure control to a target of less than 120 mmHg systolic resulted in less increase in WMH<sup>43</sup> and reduced risk of mild cognitive impairment or dementia. Ha This study shows that WMH progression is modifiable and confirms hypertension as a causal factor. However, as noted above, hypertension and other vascular risk factors account for only 15% of the variation in WMH volume in the population. Progression of WMH in clinical trial cohorts, despite full application of conventional secondary stroke prevention, has been repeatedly described. This suggests that there are probably other, undiscovered, pathways to WMH prevention that may be unique to CSVD and not blocked by treatment with antithrombotics, antihypertensives and statins.

Escalating the intensity of antithrombotics is probably not the answer to preventing stroke and functional decline in CSVD. MRI substudies of two clinical trials showed that the addition of either low dose or full dose rivaroxaban did not reduce the incidence of new small subcortical infarcts. A6,47 The Secondary Prevention of Small Subcortical Strokes (SPS3) clinical trial showed that the addition of clopidogrel to aspirin did not reduce the incidence of new strokes or cognitive decline. It is uncertain whether aspirin should be used in patients with covert brain infarcts or lacunes, and this should be tested in a future clinical trial.

The Framework for Clinical Trials in Cerebral Small Vessel Disease group has provided consensus recommendations for good practices for trials for CSVD, including precisely defining the CSVD type under study, using neuroimaging biomarkers for patient selection and for measuring surrogate outcomes in early phase trials, and selection of appropriate cognitive and functional endpoints.<sup>61</sup> Early phase, proof-of-concept trials that have recently been completed or are underway are testing a range of interventions including lifestyle modification, physical activity, neuroprotectants and vasodilating antihypertensives.<sup>50</sup> The Canadian Consortium on Neurodegeneration in Aging is coordinating a pilot trial of the adherence and tolerability of remote ischemic conditioning for mild cognitive impairment due to CSVD.<sup>51</sup> In remote ischemic conditioning, blood flow is temporarily interrupted in a body part (in this case, the arm is rendered ischemic via inflation of a sphygmomanometer cuff) which conditions remote organs, including the brain, to protect themselves via induction of anti-inflammatory, anti-oxidant and anti-apoptotic pathways.<sup>52</sup> Small trials have previously been conducted in patients with CSVD with some suggestion of WMH regression, 53,54 but more research is needed.

The recent phase 2 LACI-2 trial showed encouraging trends for the potential efficacy of isosorbide dinitrate and cilostazol in patients with clinical lacunar ischemic stroke. <sup>55</sup> LACI-2 used innovative secondary clinical endpoints, including a composite endpoint with cognitive impairment as one of the components (along with stroke, cardiovascular events and death) and a seven-level ordinal rating of cognitive function based on telephone Montreal Cognitive Assessment and functional scales (Barthel Index and modified Rankin scale). These promising new endpoints, integrating cognitive function with major adverse cardiovascular events and death, deserve more investigation.

#### **Conclusions**

CSVDs are among the most common age-related pathologies of the brain and are a significant cause of dementia and stroke. Arteriolosclerosis and CAA are the best recognized CSVDs. The clinical and radiological manifestations are diverse. The inability to visualize small arteries and veins directly makes research on them more difficult than for large arteries and veins. However, advances in quantitative imaging methods, including physiological imaging such as measurement of cerebrovascular reactivity and increased vascular permeability, are beginning to allow investigation of the early effects of CSVD in living people. Because the small vessels are in such close contact with other cells of the neurovascular unit, they are implicated in many unique functions of the brain. This makes CSVDs important targets for research on new mechanisms to promote brain health and prevent dementia.

Author contributions. Dr. Smith conceived of and wrote the article.

**Funding statement.** Dr Smith has received grant funding from the Canadian Institutes of Health Research, Brain Canada, Weston Brain Institute and Weston Family Foundation to study cerebral small vessel disease. The author wishes to acknowledge Aurora Smith for medical illustrations used in Figure 4. Dall-E (OpenAI, San Francisco) was used to generate clip art for Figure 4.

**Competing interests.** Dr Smith reports personal consulting for Alnylam Pharmaceuticals, Eisai and Eli Lilly.

#### References

- Pantoni L. Cerebral small vessel disease: from pathogenesis and clinical characteristics to therapeutic challenges. Lancet Neurol. 2010;9:689–701.
- Duering M, Biessels GJ, Brodtmann A, et al. Neuroimaging standards for research into small vessel disease-advances since 2013. Lancet Neurol. 2023;22:602–18.
- Matthews FE, Brayne C, Lowe J, et al. Epidemiological pathology of dementia: attributable-risks at death in the medical research council cognitive function and ageing study. PLoS Med. 2009;6:e1000180.
- Oveisgharan S, Kim N, Agrawal S, et al. Brain and spinal cord arteriolosclerosis and its associations with cerebrovascular disease risk factors in community-dwelling older adults. Acta Neuropathol. 2023;145: 219–33.
- Charidimou A, Boulouis G, Frosch MP, et al. The Boston criteria version 2.0 for cerebral amyloid angiopathy: a multicentre, retrospective, MRIneuropathology diagnostic accuracy study. Lancet Neurol. 2022;21:714–25.
- Revesz T, Holton JL, Lashley T, et al. Genetics and molecular pathogenesis
  of sporadic and hereditary cerebral amyloid angiopathies. Acta
  Neuropathol. 2009;118:115–30.
- Greenberg SM, Bacskai BJ, Hernandez-Guillamon M, Pruzin J, Sperling R, van Veluw SJ. Cerebral amyloid angiopathy and Alzheimer disease - one peptide, two pathways. Nat Rev Neurol. 2020;16:30–42.
- Viswanathan A, Patel P, Rahman R, et al. Tissue microstructural changes are independently associated with cognitive impairment in cerebral amyloid angiopathy. Stroke. 2008;39:1988–92.
- Case NF, Charlton A, Zwiers A, et al. Cerebral amyloid angiopathy is associated with executive dysfunction and mild cognitive impairment. Stroke. 2016;47:2010–6.
- Biffi A, Bailey D, Anderson CD, et al. Risk factors associated with early vs delayed dementia after intracerebral hemorrhage. JAMA Neurol. 2016; 73:969.
- 11. Moulin S, Labreuche J, Bombois S, et al. Dementia risk after spontaneous intracerebral haemorrhage: a prospective cohort study. Lancet Neurol. 2016;15:820–9.
- 12. Durrani R, Wang M, Cox E, et al. Mediators of cognitive impairment in cerebral amyloid angiopathy. Int J Stroke Soc. 2023;18:78–84.
- Moody DM, Brown WR, Challa VR, Anderson RL. Periventricular venous collagenosis: association with leukoaraiosis. Radiolog. 1995;194:469–76.
- Deguchi I, Takahashi S. Pathophysiology and optimal treatment of intracranial branch atheromatous disease. J Atheroscler Thromb. 2023; 30:701-9.
- Sacco S, Marini C, Totaro R, Russo T, Cerone D, Carolei A. A populationbased study of the incidence and prognosis of lacunar stroke. Neurology. 2006;66:1335–8.

- Raposo N, Zanon Zotin MC, Seiffge DJ, et al. A causal classification system for intracerebral hemorrhage subtypes. Ann Neurol. 2023;93:16–28.
- Neuropathology Group of the Medical Research Council Cognitive Function and Ageing Study (MRC CFAS). Pathological correlates of lateonset dementia in a multicentre, community-based population in England and Wales. Lancet. 2001;357:169–175.
- Boyle PA, Yu L, Leurgans SE, et al. Attributable risk of Alzheimer's dementia attributed to age-related neuropathologies. Ann Neurol. 2019;85: 114–24.
- Nichols E, Merrick R, Hay SI, et al. The prevalence, correlation, and cooccurrence of neuropathology in old age: harmonisation of 12 measures across six community-based autopsy studies of dementia. Lancet Healthy Longevity. 2023;4:e115–e25.
- Schneider JA, Boyle PA, Arvanitakis Z, Bienias JL, Bennett DA. Subcortical infarcts, Alzheimer's disease pathology, and memory function in older persons. Ann Neurol. 2007;62:59–66.
- Yashiro S, Kameda H, Chida A, et al. Evaluation of lenticulostriate arteries changes by 7 T magnetic resonance angiography in Type 2 Diabetes. J Atheroscler Thromb. 2018;25:1067–75.
- Rodrigues MA, Samarasekera N, Lerpiniere C, et al. The edinburgh CT and genetic diagnostic criteria for lobar intracerebral haemorrhage associated with cerebral amyloid angiopathy: model development and diagnostic test accuracy study. Lancet Neurol. 2018;17:232–40.
- Vernooij MW, Ikram MA, Tanghe HL, et al. Incidental findings on brain MRI in the general population. N Engl J Med. 2007;357:1821–8.
- Debette S, Schilling S, Duperron MG, Larsson SC, Markus HS. Clinical significance of magnetic resonance imaging markers of vascular brain injury: a systematic review and meta-analysis. JAMA Neurol. 2018;76: 81–94
- Kent DM, Leung LY, Zhou Y, et al. Association of silent cerebrovascular disease identified using natural language processing and future ischemic stroke. Neurology. 2021;97:e1313–e21.
- Kent DM, Leung LY, Zhou Y, et al. Association of incidentally discovered covert cerebrovascular disease identified using natural language processing and future dementia. J Am Heart Assoc. 2023;12:e027672.
- 27. Iadecola C, Smith EE, Anrather J, et al. The neurovasculome: key roles in brain health and cognitive impairment: a scientific statement from the American heart association/American stroke association. Stroke. 2023;54: e251–e71.
- Blair GW, Doubal FN, Thrippleton MJ, Marshall I, Wardlaw JM. Magnetic resonance imaging for assessment of cerebrovascular reactivity in cerebral small vessel disease: a systematic review. J Cereb Blood Flow Metab. 2016;36:833–41.
- Beaudin AE, McCreary CR, Mazerolle EL, et al. Cerebrovascular reactivity across the entire brain in cerebral amyloid angiopathy. Neurology. 2022;98: e1716–e28.
- van Opstal AM, van Rooden S, van Harten T, et al. Cerebrovascular function in presymptomatic and symptomatic individuals with hereditary cerebral amyloid angiopathy: a case-control study. Lancet Neurol. 2017;16:115–22.
- Thrippleton MJ, Backes WH, Sourbron S, et al. Quantifying blood-brain barrier leakage in small vessel disease: review and consensus recommendations. Alzheimer's Dementia. 2019;15:840–58.
- Wardlaw JM, Smith C, Dichgans M. Small vessel disease: mechanisms and clinical implications. Lancet Neurol. 2019;18:684–96.
- Chabriat H, Joutel A, Dichgans M, Tournier-Lasserve E, Bousser MG. CADASIL. Lancet Neurol. 2009;8:643–53.
- Koemans EA, Chhatwal JP, van Veluw SJ, et al. Progression of cerebral amyloid angiopathy: a pathophysiological framework. Lancet Neurol. 2023;22:632–42.
- Humphreys CA, Smith C, Wardlaw JM. Correlations in post-mortem imaging-histopathology studies of sporadic human cerebral small vessel disease: a systematic review. Neuropathol Appl Neurobiol. 2021;47:910–30.
- Wardlaw JM, Allerhand M, Doubal FN, et al. Vascular risk factors, largeartery atheroma, and brain white matter hyperintensities. Neurology. 2014;82:1331–8.
- Koohi F, Harshfield EL, Markus HS. Contribution of conventional cardiovascular risk factors to brain white matter hyperintensities. J Am Heart Assoc. 2023;12:e030676.

- 38. Yang Y, Knol MJ, Wang R, et al. Epigenetic and integrative cross-omics analyses of cerebral white matter hyperintensities on MRI. Brain. 2023;146:492–506.
- Smith EE. What turns the white matter white? Metabolomic clues to the origin of age-related cerebral white matter hyperintensities. Circulation. 2022;145:1053-5.
- 40. Sliz E, Shin J, Ahmad S, et al. Circulating metabolome and white matter hyperintensities in women and men. Circulation. 2022;145:1040–52.
- Harshfield EL, Sands CJ, Tuladhar AM, de Leeuw FE, Lewis MR, Markus HS. Metabolomic profiling in small vessel disease identifies multiple associations with disease severity. Brain. 2022;145:2461–71.
- Wardlaw JM, Debette S, Jokinen H, et al. ESO guideline on covert cerebral small vessel disease. Eur Stroke J. 2021;6:CXI–CLXII.
- 43. Nasrallah IM, Pajewski NM, Pajewski AP, Sprint Mind Investigators for the SPRINT Research Group, et al. Association of intensive vs standard blood pressure control with cerebral white matter lesions. JAMA. 2019;322: 524–34.
- Williamson AD, Pajewski NM, Auchus AP, Sprint Mind Investigators for the SPRINT Research Group, et al. Effect of intensive vs standard blood pressure control on probable dementia: a randomized clinical trial. JAMA. 2019;321:553–61.
- 45. Cavalieri M, Schmidt R, Chen C, et al. B vitamins and magnetic resonance imaging-detected ischemic brain lesions in patients with recent transient ischemic attack or stroke: the VITAmins TO prevent stroke (VITATOPS) MRI-substudy. Stroke. 2012;43:3266–70.
- 46. Sharma M, Smith EE, Pearce LA, et al. Rivaroxaban versus aspirin for prevention of covert brain infarcts in patients with embolic stroke of undetermined source: NAVIGATE ESUS MRI substudy. Int J Stroke Soc. 2021;17:17474930211058012–805.
- Sharma M, Hart RG, Smith EE, et al. Rivaroxaban for prevention of covert brain infarcts and cognitive decline: the COMPASS MRI substudy. Stroke. 2020;51:2901–9.
- Benavente OR, White CL, Pearce L, et al. The secondary prevention of small subcortical strokes (SPS3) study. IntJ Stroke. 2011;6:164–75.
- 49. Pearce LA, McClure LA, Anderson DC, et al. Effects of long-term blood pressure lowering and dual antiplatelet treatment on cognitive function in patients with recent lacunar stroke: a secondary analysis from the SPS3 randomised trial. Lancet Neurol. 2014;13:1177–85.
- Smith EE, Markus HS. New treatment approaches to modify the course of cerebral small vessel diseases. Stroke. 2020;51:38–46.
- Ganesh A, Barber P, Black SE, et al. Trial of remote ischaemic preconditioning in vascular cognitive impairment (TRIC-VCI): protocol. BMJ Open. 2020;10:e040466.
- Hess DC, Blauenfeldt RA, Andersen G, et al. Remote ischaemic conditioning-a new paradigm of self-protection in the brain. Nat Rev Neurol. 2015;11:698–710.
- Mi T, Yu F, Ji X, Sun Y, Qu D. The interventional effect of remote ischemic preconditioning on cerebral small vessel disease: a pilot randomized clinical trial. Eur Neurol. 2016;76:28–34.
- Wang Y, Meng R, Song H, et al. Remote ischemic conditioning may improve outcomes of patients with cerebral small-vessel disease. Stroke. 2017;48: 3064–72.
- 55. Wardlaw JM, Woodhouse LJ, Mhlanga etal II. Isosorbide mononitrate and cilostazol treatment in patients with symptomatic cerebral small vessel disease: the lacunar intervention trial-2 (LACI-2) randomized clinical trial. JAMA Neurol. 2023;80:682–92.
- 56. Dao E, Tam R, Hsiung GR, et al. Exploring the contribution of myelin content in normal appearing white matter to cognitive outcomes in cerebral small vessel disease. J Alzheimer's Dis. 2021;80:91–101.
- 57. Thrippleton MJ, Shi Y, Blair G, et al. Cerebrovascular reactivity measurement in cerebral small vessel disease: rationale and reproducibility of a protocol for MRI acquisition and image processing. Int J Stroke. 2018;13:195–206.
- 58. Shi Y, Thrippleton MJ, Makin SD, et al. Cerebral blood flow in small vessel disease: a systematic review and meta-analysis. J Cereb Blood Flow Metab. 2016;36:1653–67.
- Bordes C, Sargurupremraj M, Mishra A, Debette S. Genetics of common cerebral small vessel disease. Nat Rev Neurol. 2022;18:84–101.

- 60. Taylor-Bateman V, Gill D, Georgakis M, et al. Cardiovascular risk factors and MRI markers of cerebral small vessel disease: a mendelian randomization study. Neurology. 2022;98:e343–e351.
- 61. Markus HS, van Der Flier WM, Smith EE, et al. Framework for clinical trials in cerebral small vessel disease (FINESSE): a review. JAMA Neurol. 2022;79:1187–98.
- Smith EE, O'Donnell M, Dagenais G, et al. Early cerebral small vessel disease and brain volume, cognition, and gait. Ann Neurol. 2015;77: 251–61.
- 63. Vermeer SE, Longstreth WT Jr., Koudstaal PJ. Silent brain infarcts: a systematic review. Lancet Neurol. 2007;6:611–9.
- 64. Hilal S, Doolabi A, Vrooman H, Ikram MK, Ikram MA, Vernooij MW. Clinical relevance of cortical cerebral microinfarcts on 1.5T magnetic resonance imaging in the late-adult population. Stroke. 2021;52:922–30.
- 65. Hilal S, Baaij LGA, de Groot M, et al. Prevalence and clinical relevance of diffusion-weighted imaging lesions: the Rotterdam study. Neurology. 2019;93:e1058–e67.
- Lara FR, Scruton AL, Pinheiro A, et al. Aging, prevalence and risk factors of MRI-visible enlarged perivascular spaces. Aging. 2022;14:6844–58.
- 67. Shoamanesh A, Akoudad S, Himali JJ, et al. Cortical superficial siderosis in the general population: the Framingham heart and Rotterdam studies. Int J Stroke. 2021;16:798–808.